

بِسْمِ اللَّهِ الرَّحْمَنِ الرَّحِيمِ



Trauma

A 5 year-old-boy splashed his face with household detergent accidentally. He complains of severe photophobia and foreign body sensation in both eyes. He has marked conjunctival chemosis. His corneas are edematous. The anterior chamber details structure are visualized. His IOP is within normal limits.



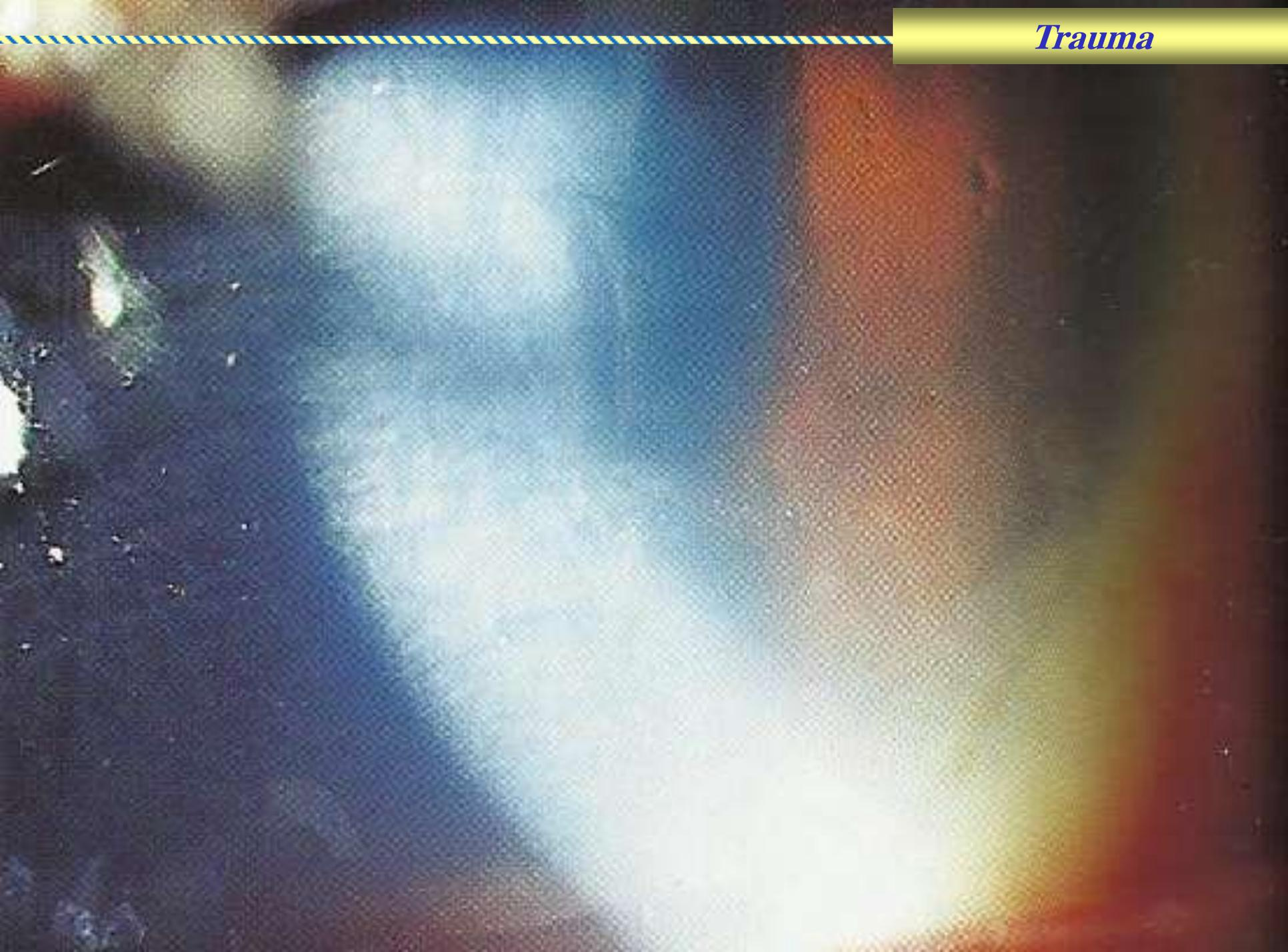

Clinical features

- History
- Photophobia
- Corneal edema



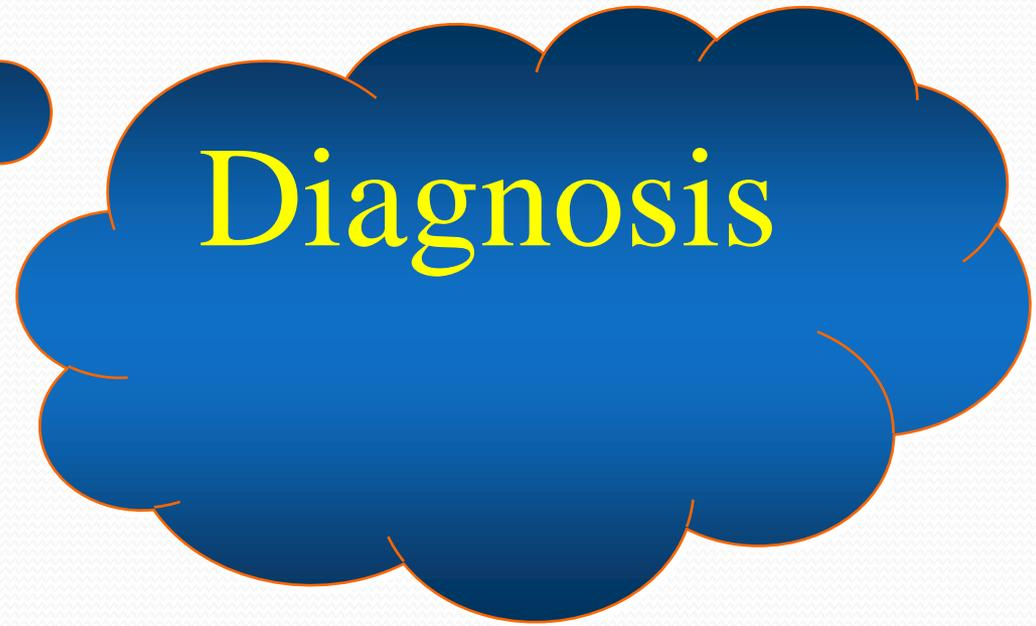

Diagnosis



Treatment

THANK YOU