

بِسْمِ اللَّهِ الرَّحْمَنِ الرَّحِيمِ

- **A 50-year-old male complaining of red eyes. He woke up with the lids stuck together . No history of pain or photophobia or itching. Visual acuity of both eyes 6/6 .**
- **Examination showed discharge in the inferior fornix of each eye; Bulbar conjunctiva showed injection more pronounced towards the fornices and less near the limbus, conjunctival odema . No preauricular lymphadenopathy. Ocular tension 14mmhg in both eyes**

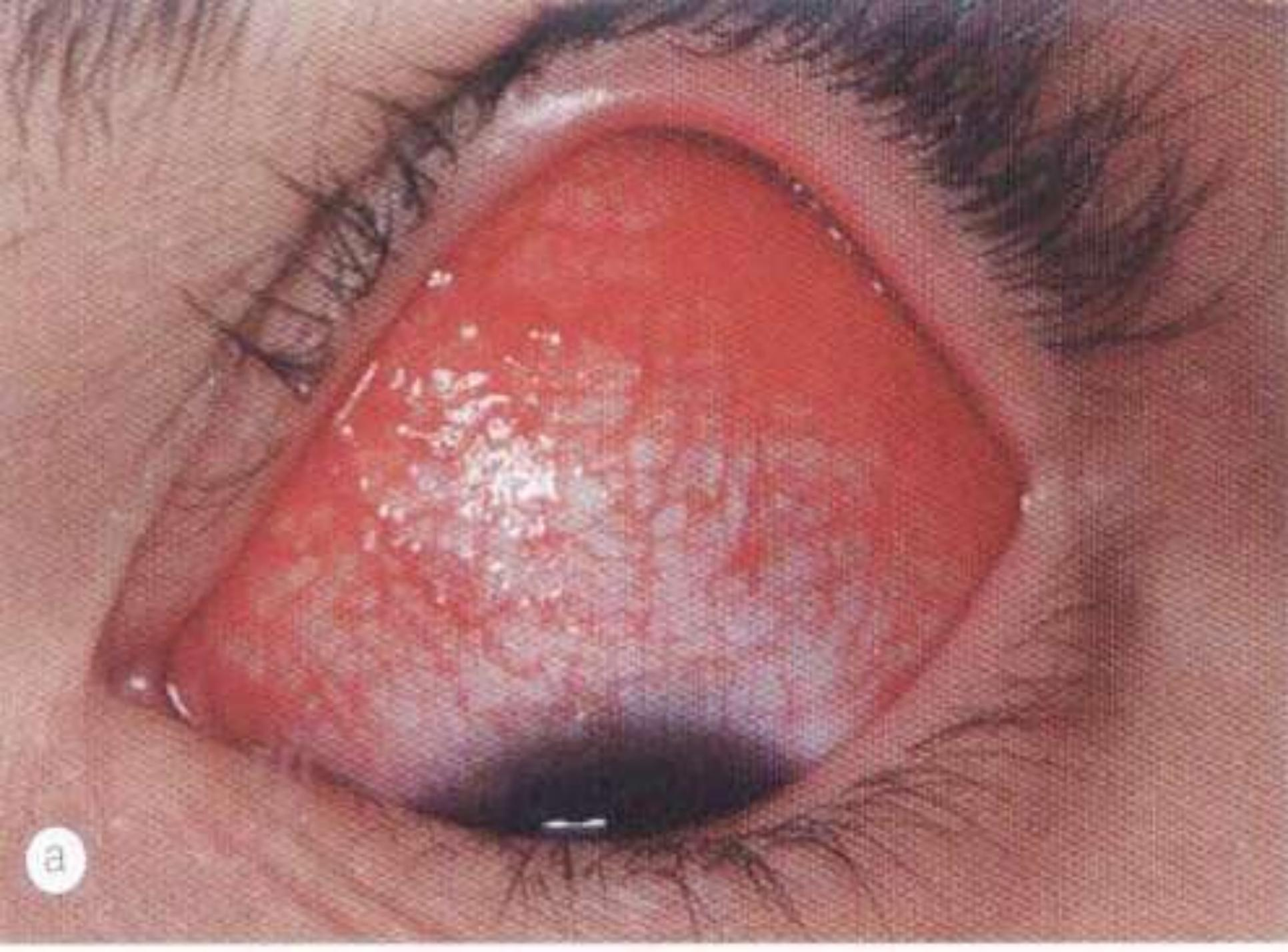

a





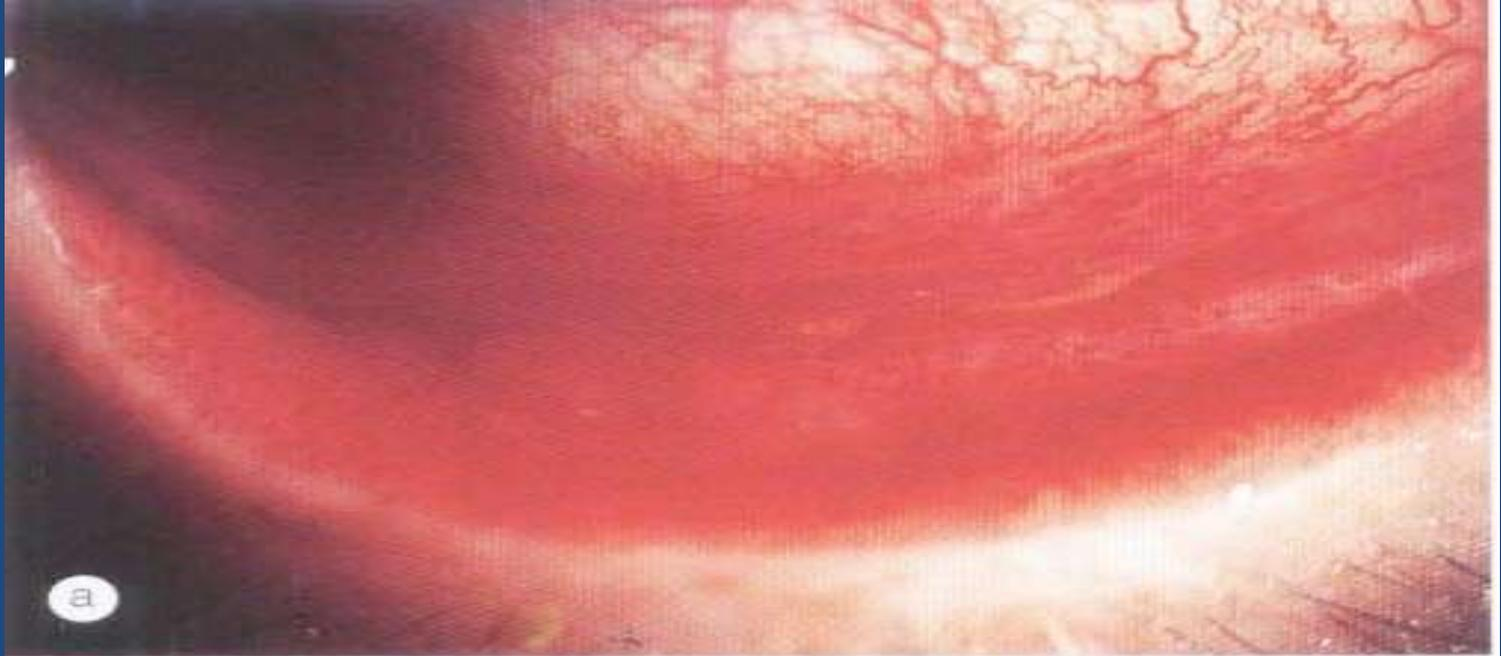

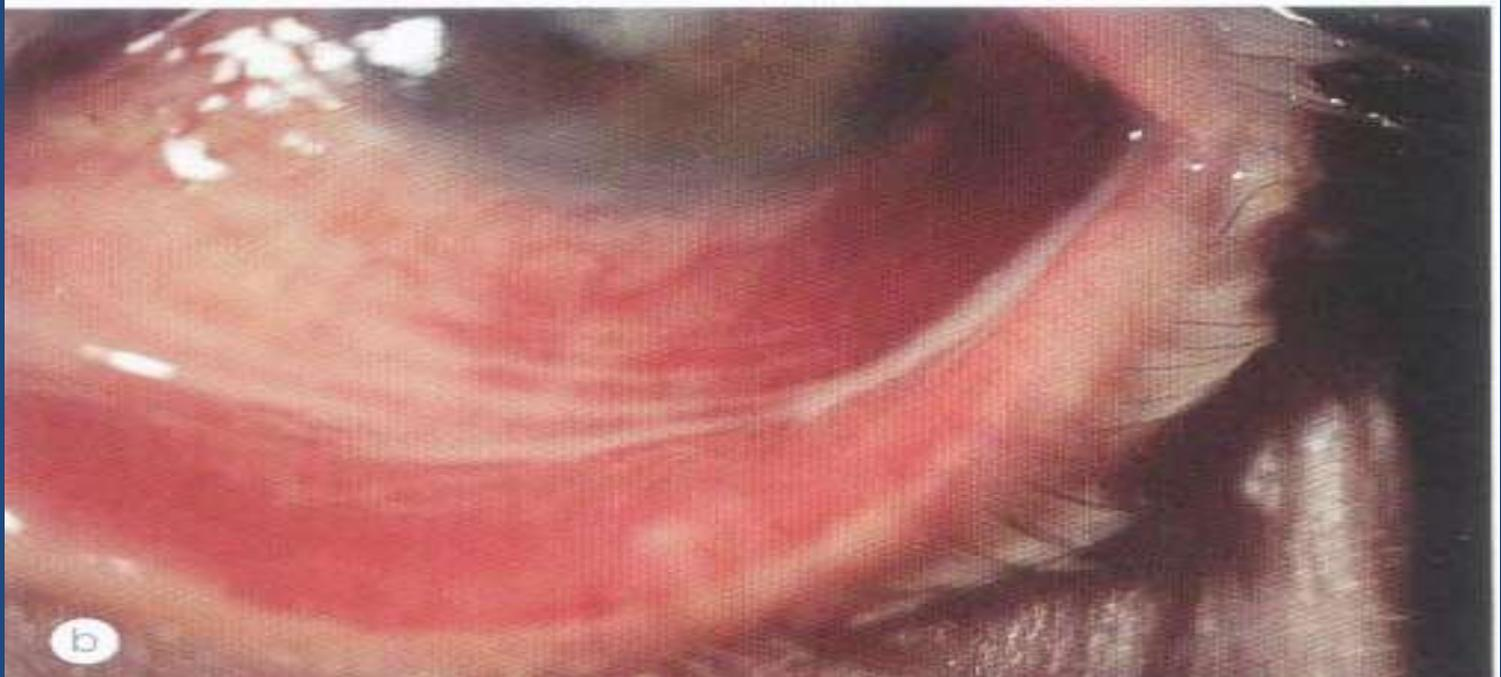

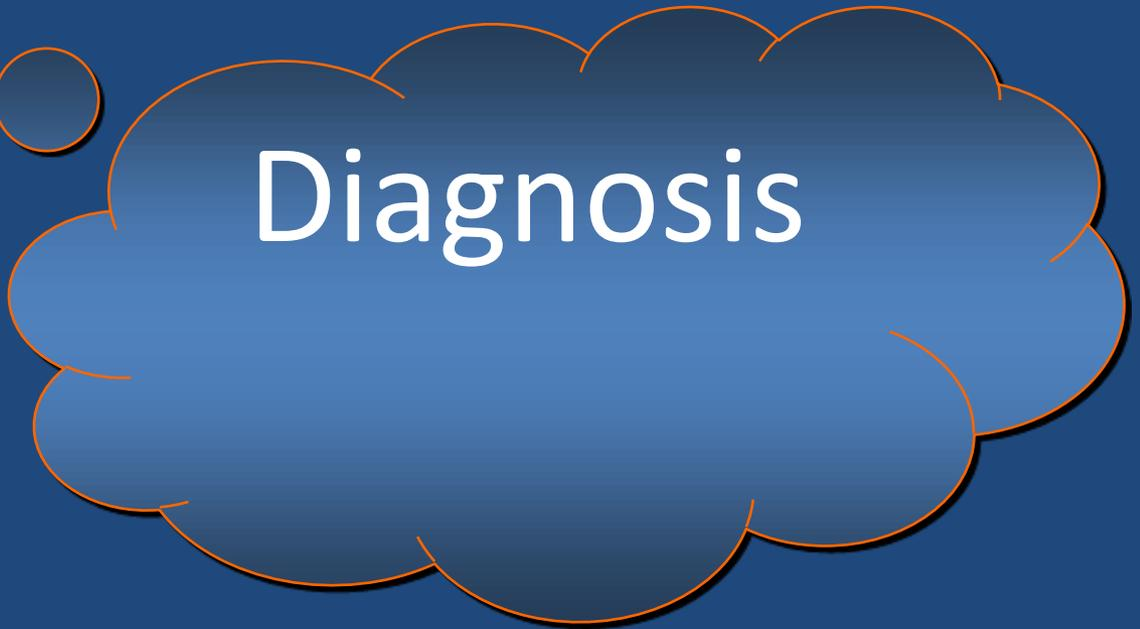

Diagnosis



Differential  
diagnosis



Treatment

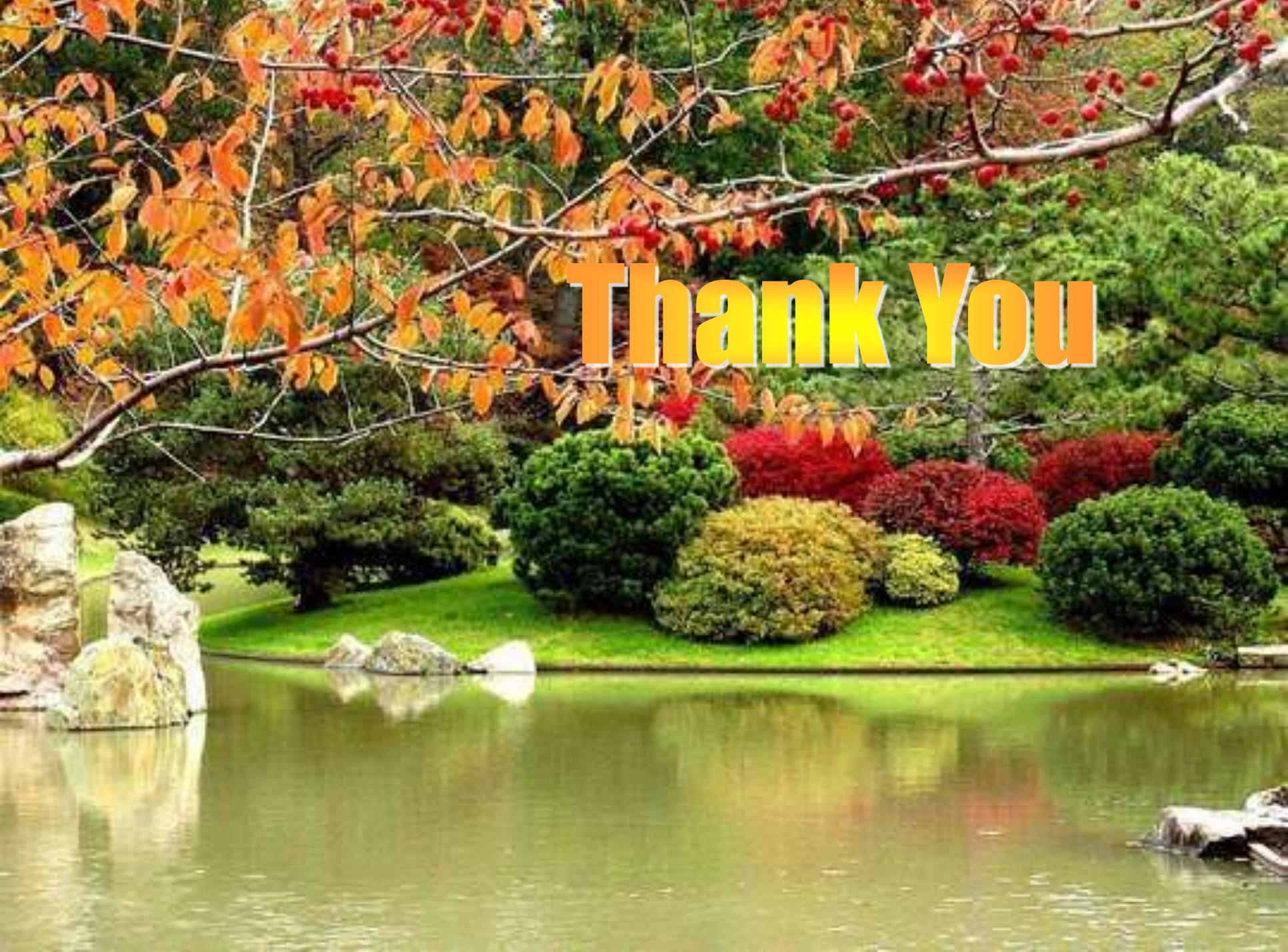

A scenic view of a pond in a Japanese garden. The foreground shows a calm body of water reflecting the surrounding greenery. In the middle ground, there are several large, rounded bushes in various colors, including green, yellow, and red. The background is filled with dense trees, some with vibrant autumn foliage in shades of orange and red. The text "Thank You" is overlaid in the center of the image in a bold, yellow font with a white outline.

**Thank You**