

بِسْمِ اللَّهِ الرَّحْمَنِ الرَّحِيمِ

Eye lid Mass

A 30-year-old man had a painless lump on his left lower lid for months. When he thought it was enlarging, he saw an ophthalmologist. His vision was 6/9 OU. A slight rubbery nontender mass was found. When the lid was flipped, slight erythema could be seen at the base of the lesion.

Eye lid mass



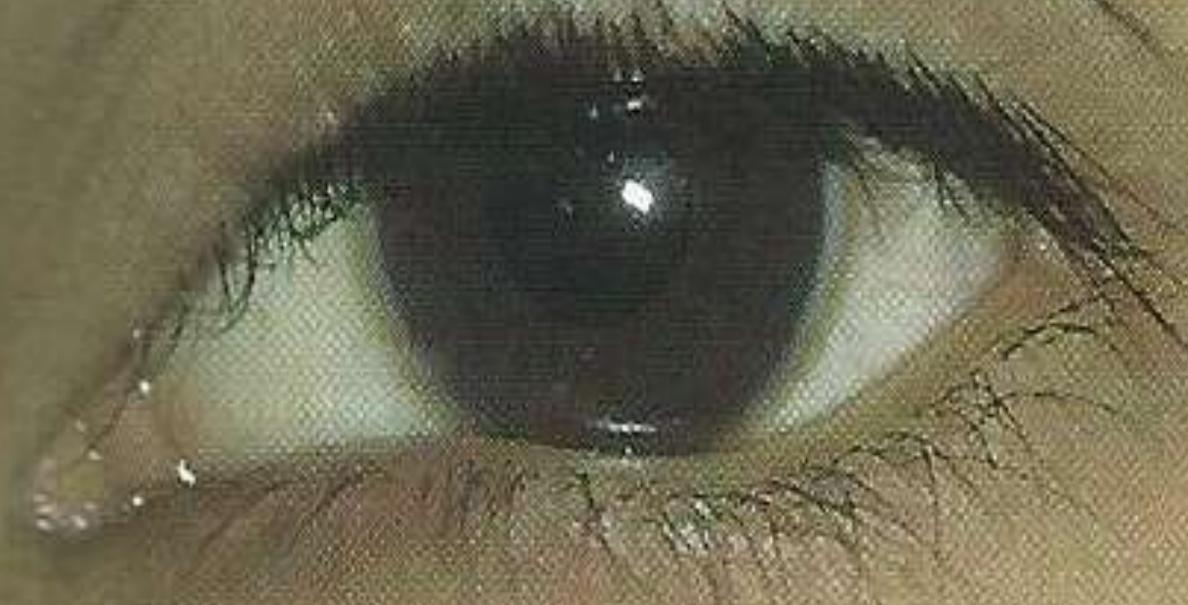

Eye lid mass

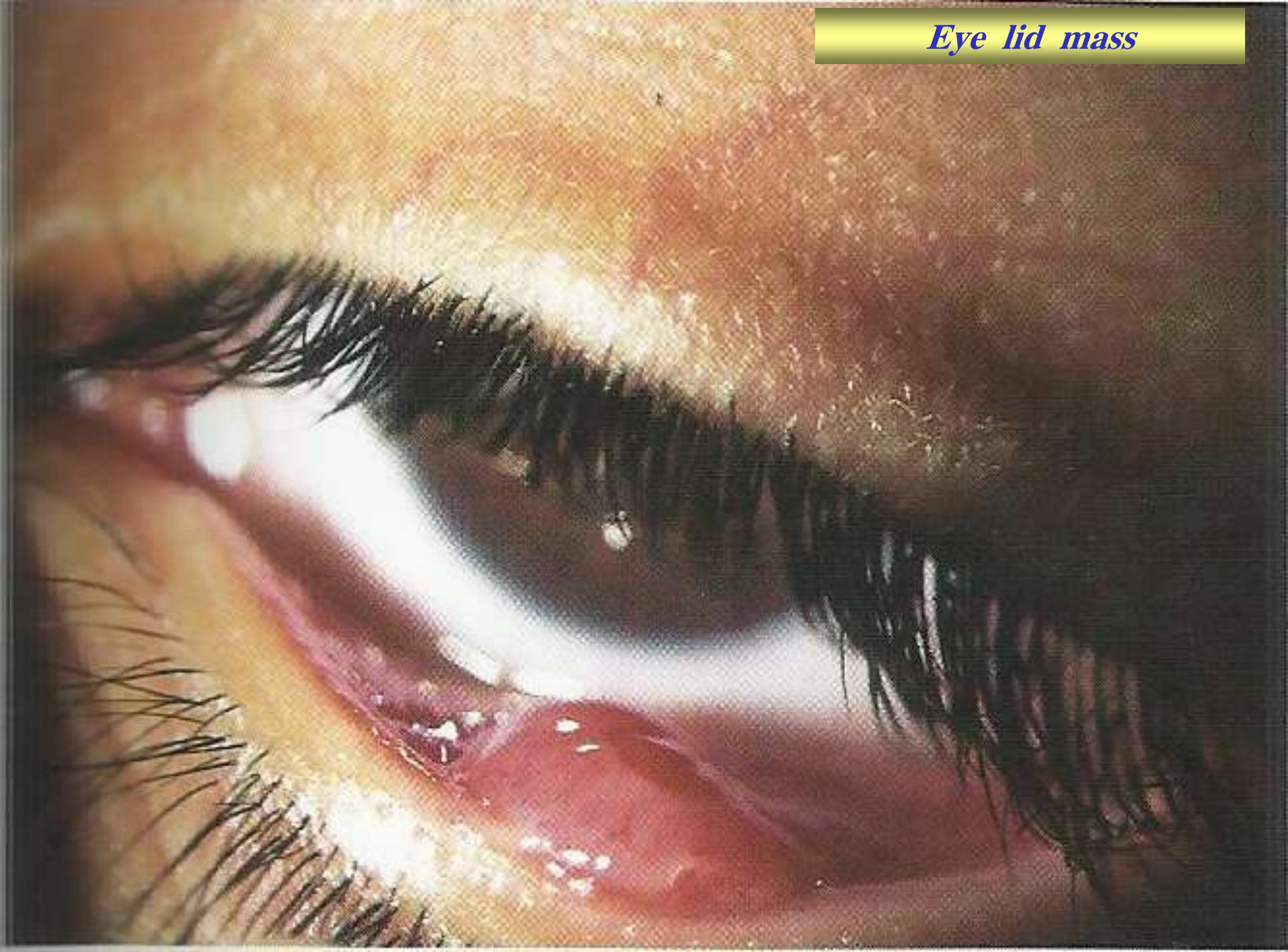

pathophysiology

- Site
- Cause
- Pain

Diagnostic clues

- Painless non tender
- Enlarging
- Visual acuity





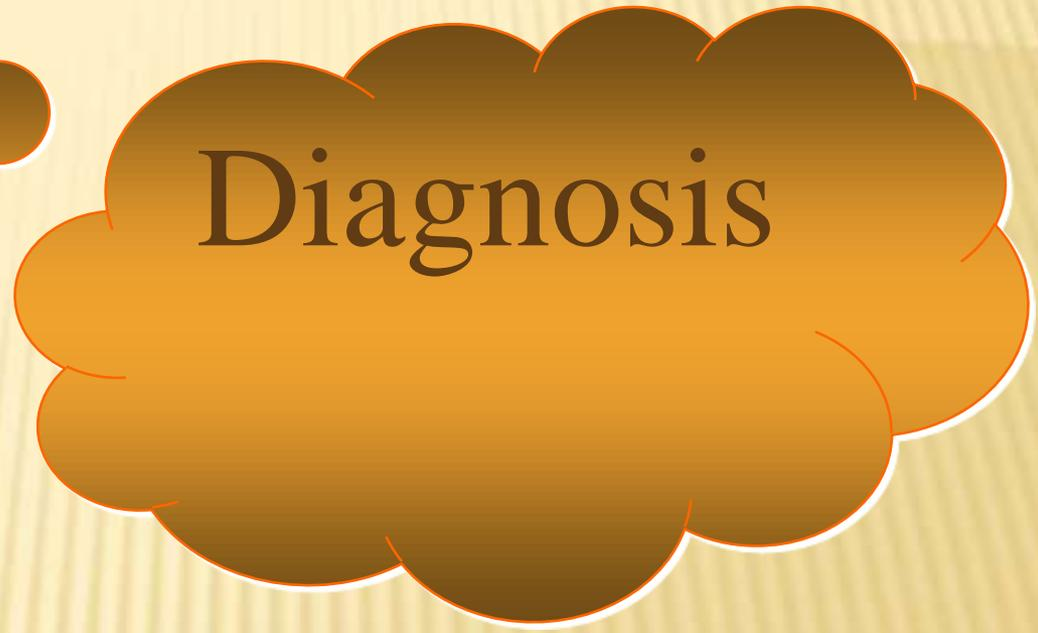

Differential
diagnosis



Treatment

Eye lid mass



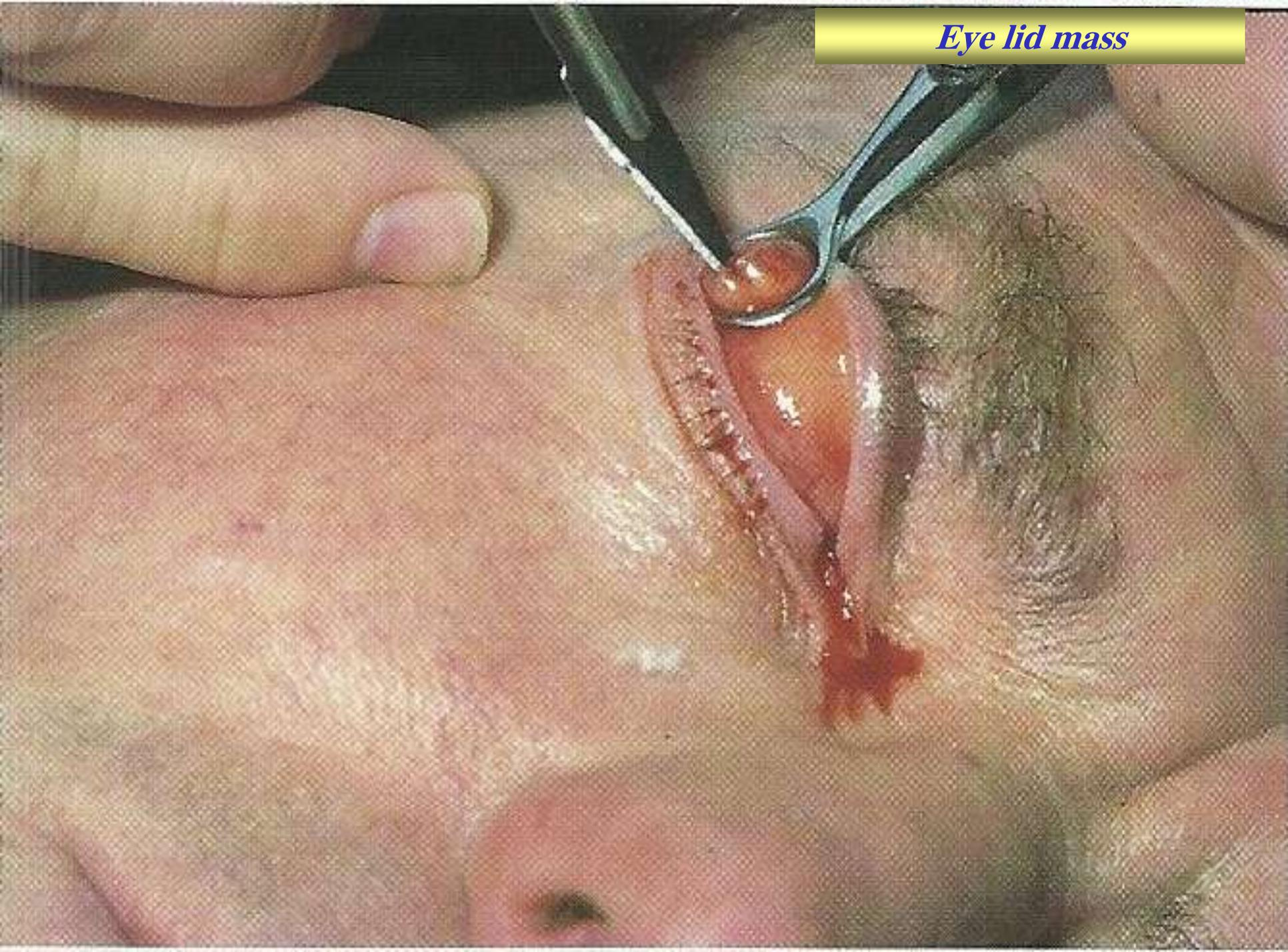

THANK YOU